Adult human finger bone

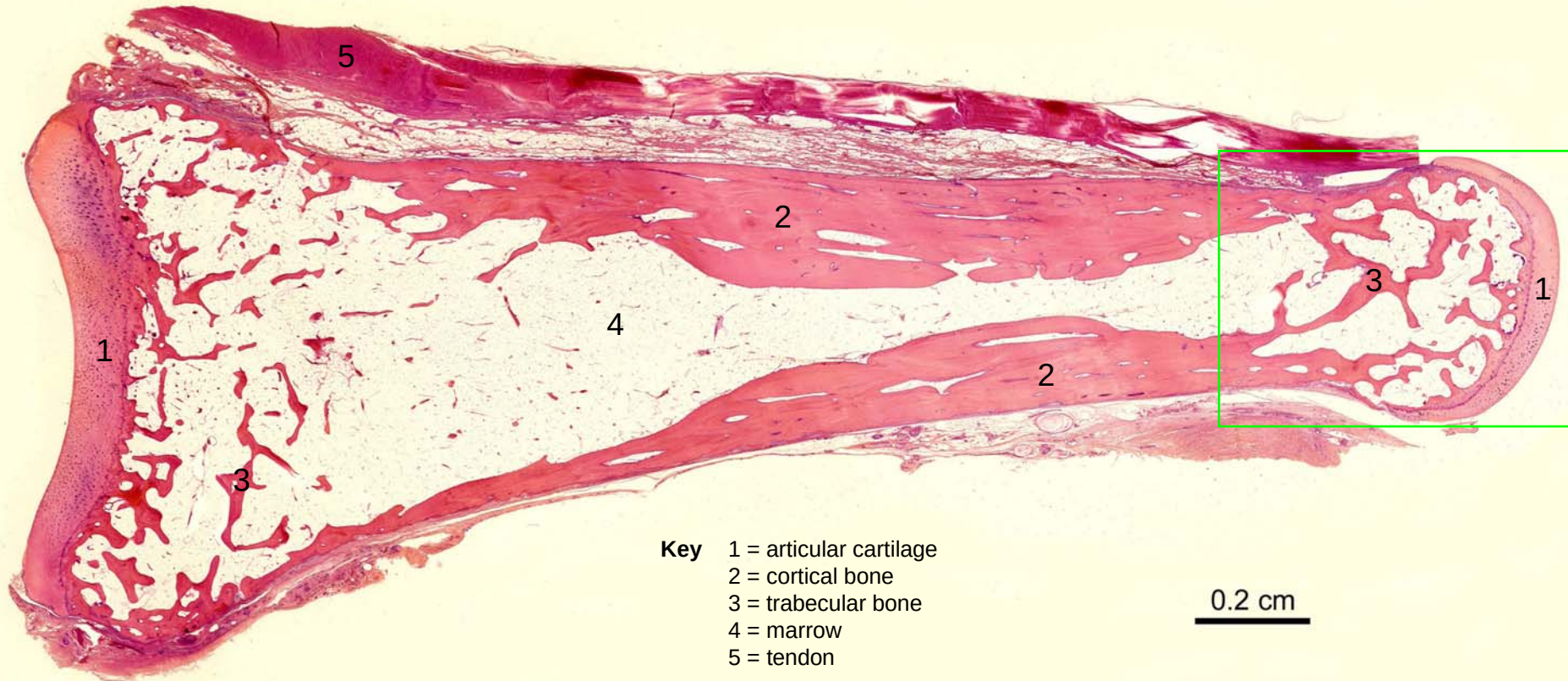

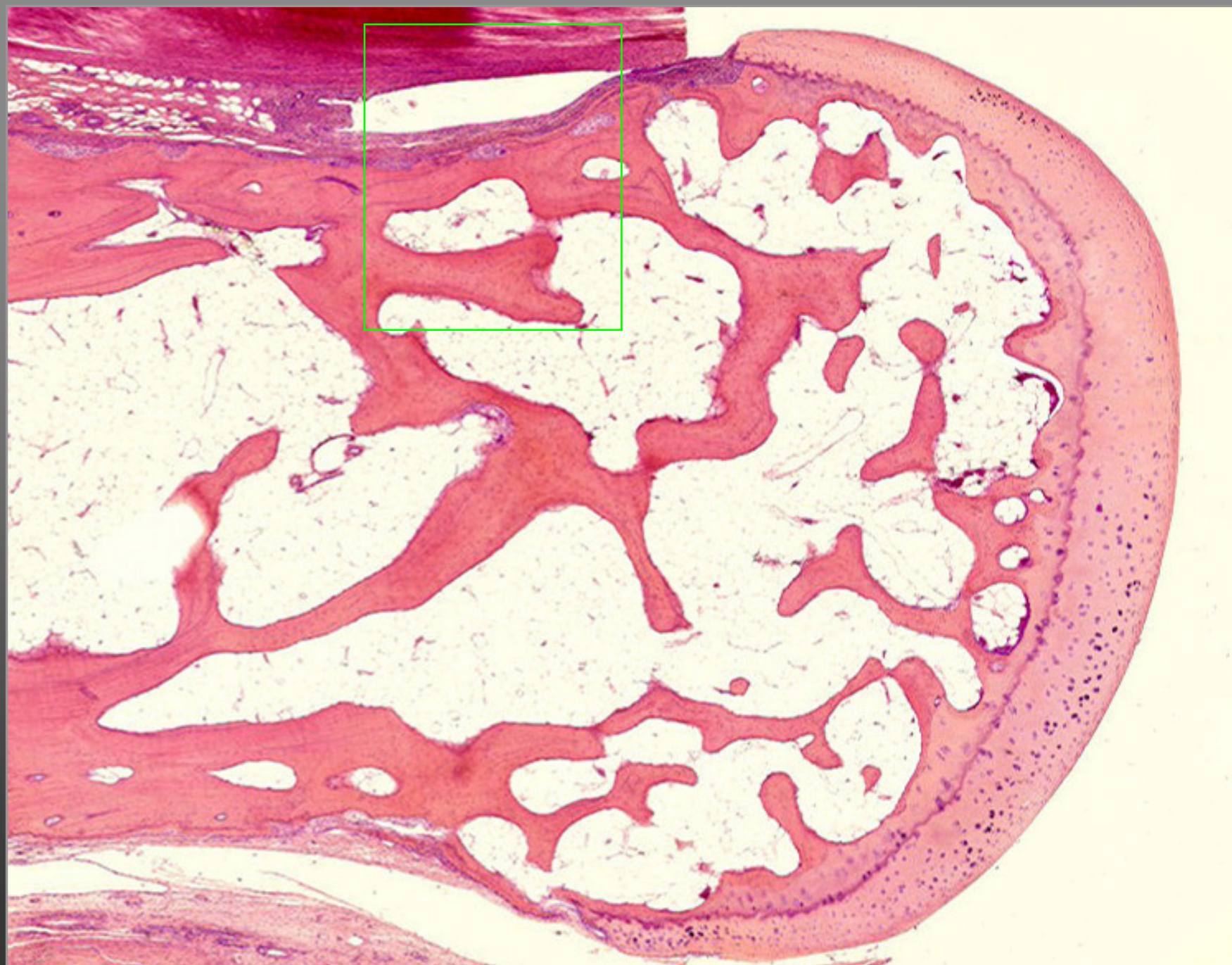

Sub-periosteal bone remodelling

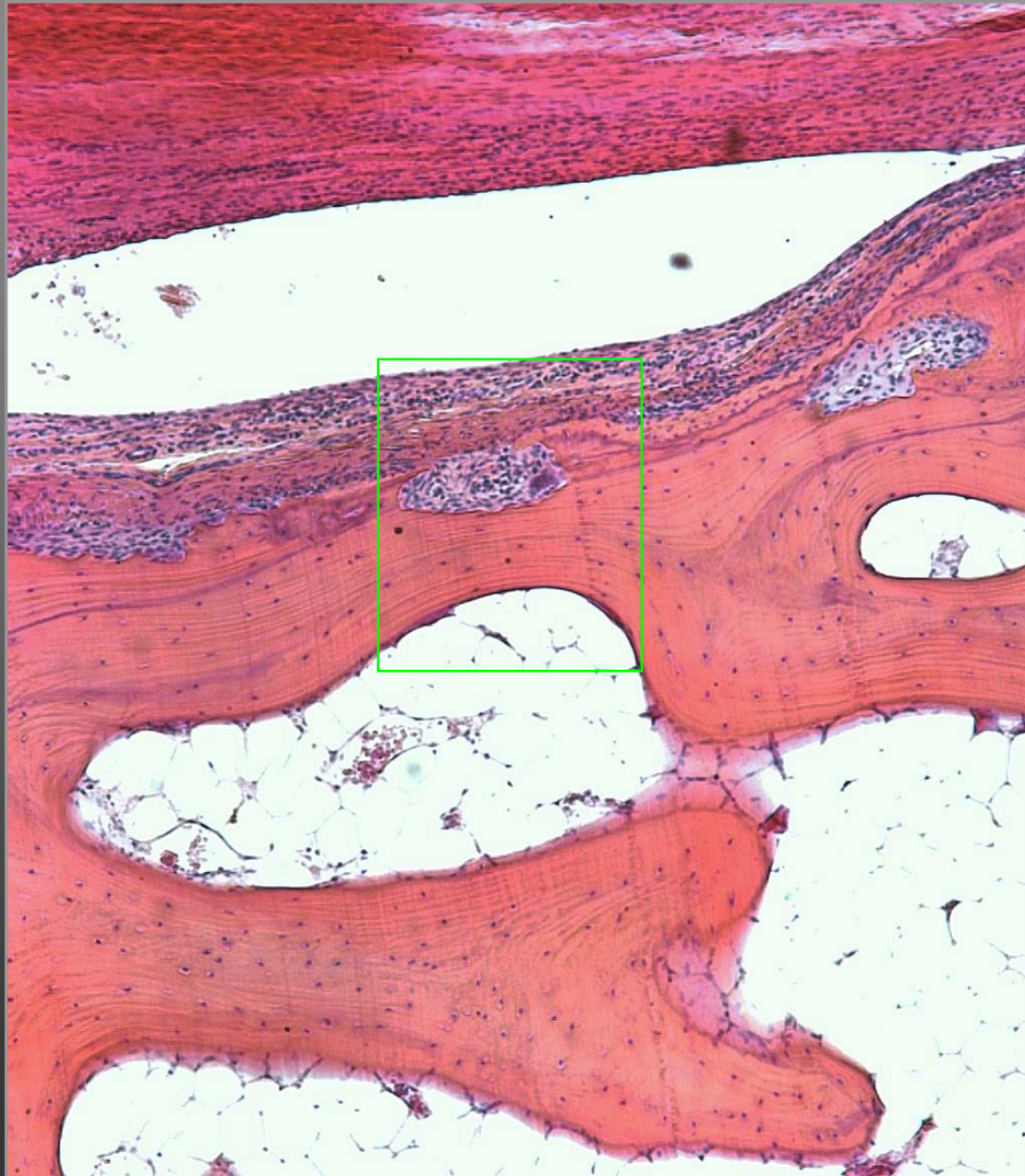

Osteoclast in resorption cavity



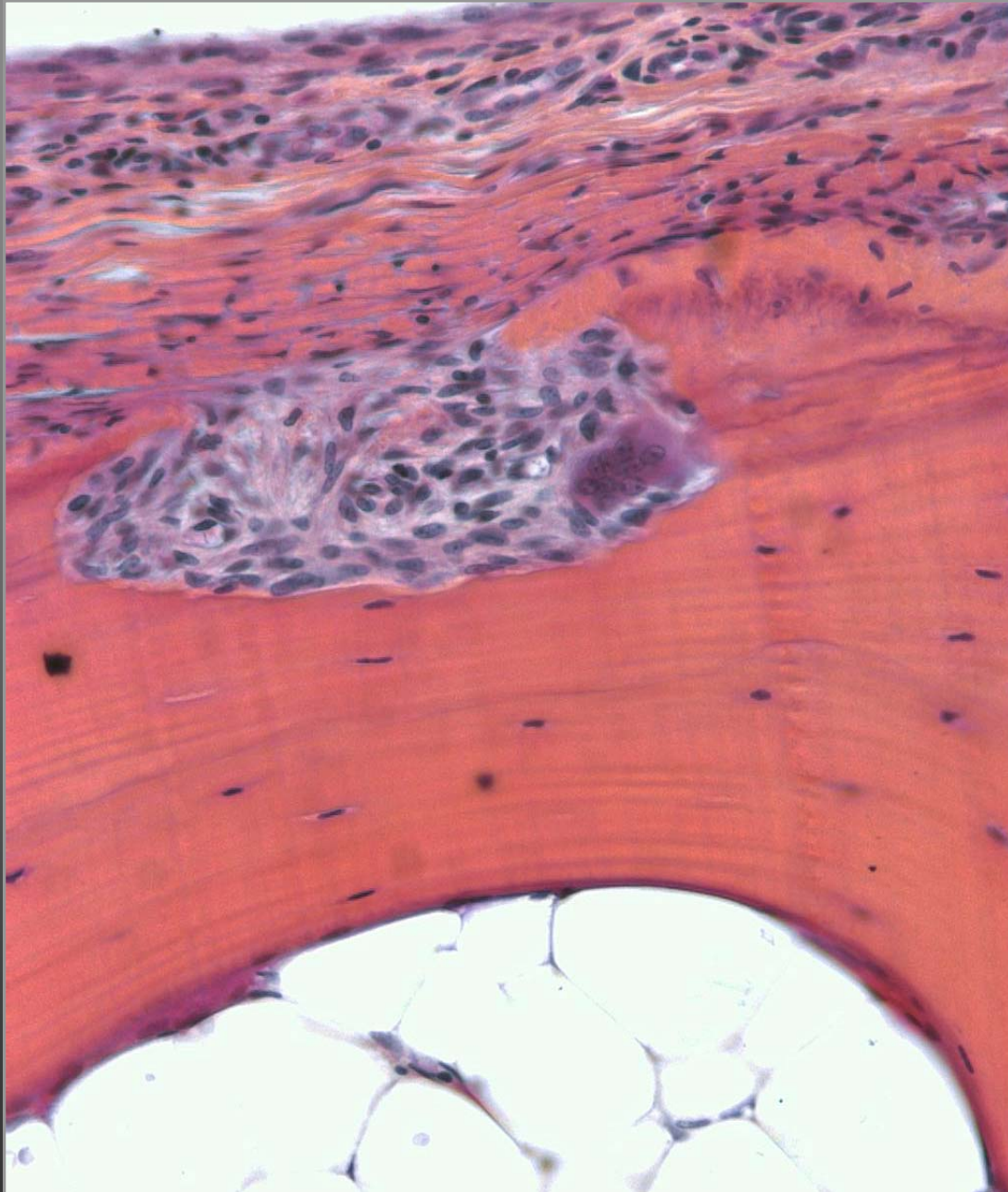

Osteonal (Haversian) systems in human cortical (finger) bone





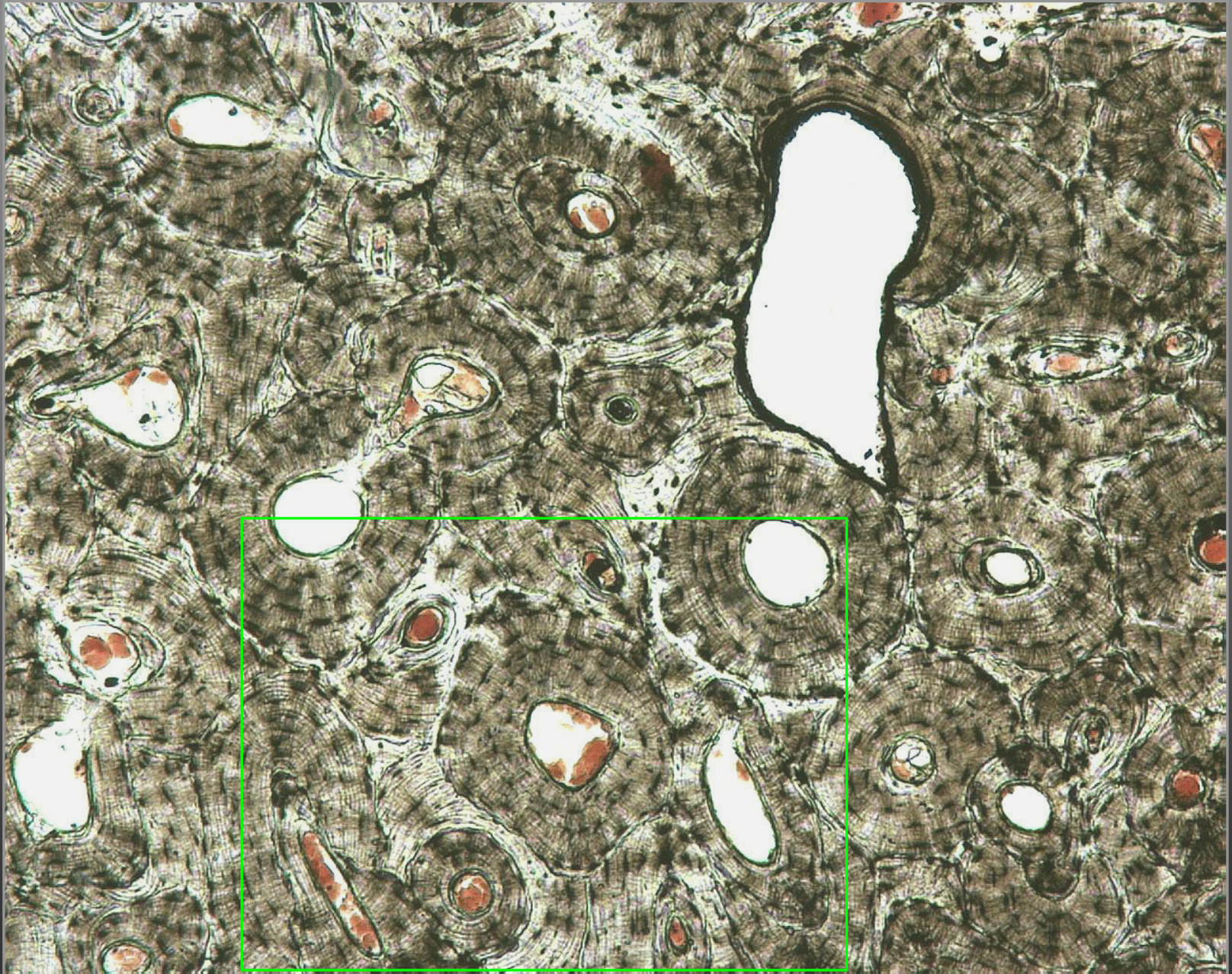

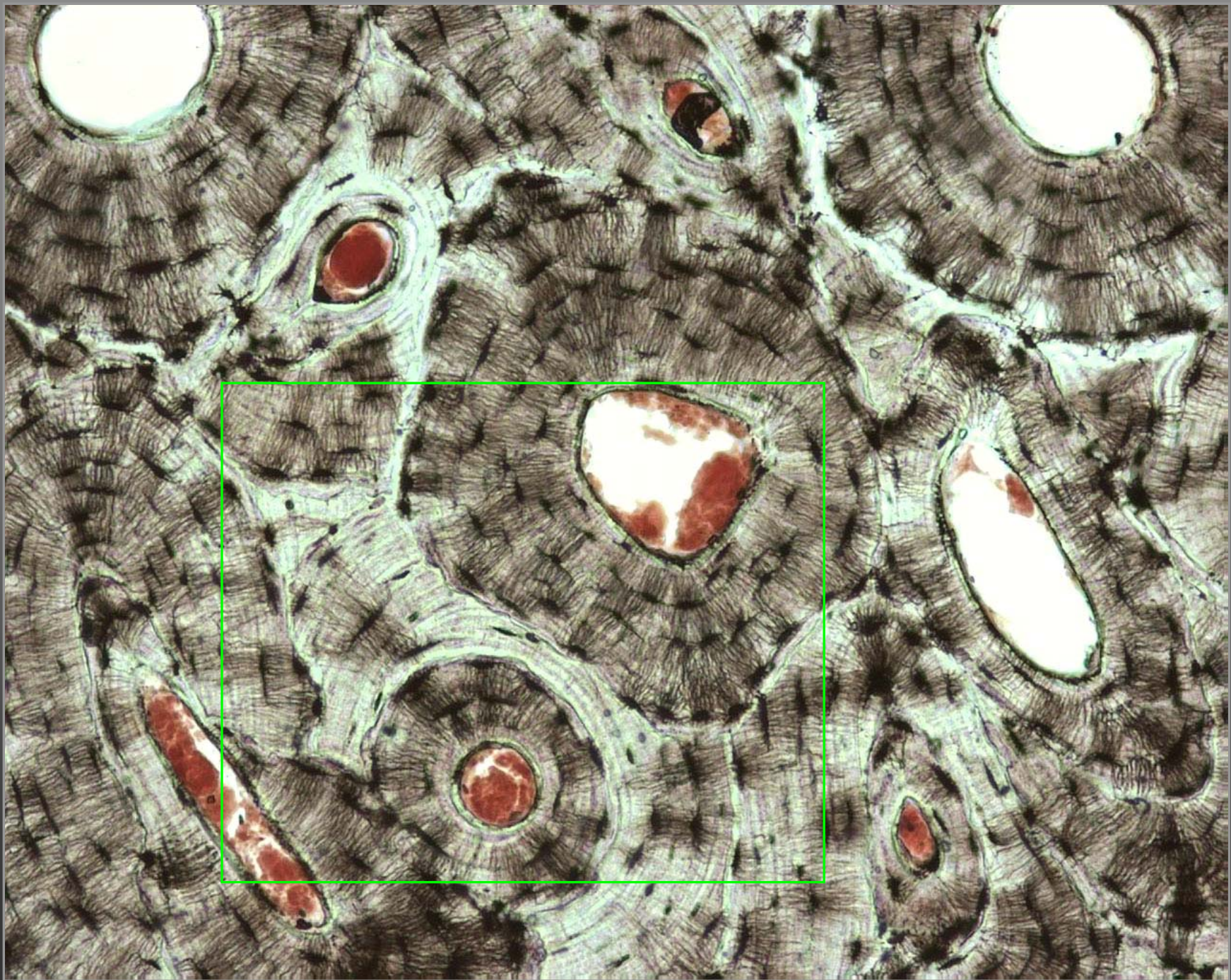

Osteocyte lacunae & canaliculae in human cortical (finger) bone

